

Unit 01-05, 16-20 G/F, Laguna Central Bldg, Greenfield City Santa Rosa, Laguna, Philippines

RADIOGRAPHIC REPORT

Name : FRADEJAS, JOSHUA MARANAN
Source : REFERRAL
Physician :
Exam : Chest PA

Age: 30 Sex: MALE
Case No. : 2633046911
Date of Request : August 10, 2026
Date of Procedure : August 10, 2026
Date of Result : August 10, 2026

There are no active lung parenchymal infiltrates.
The heart is not enlarged.
The trachea is midline.
The costophrenic angles and hemidiaphragms are intact.
The osseous structures and soft tissues are unremarkable.

IMPRESSION: NO SIGNIFICANT CHEST FINDINGS


JAMES WILLIAM J. BULAN, RRT

Rad. Tech.


ELLAINE C. CAMPO, MD, FPCR

Radiologist

Note: This report is based entirely on roentgenographic examination and should be correlated with clinical and laboratory findings.

S1001/055/1001

NOT FOR DIAGNOSTIC USE

RADEJAS^JOSHUA MARANAN

R-P→A

SR124765/030Y/M

2633046911



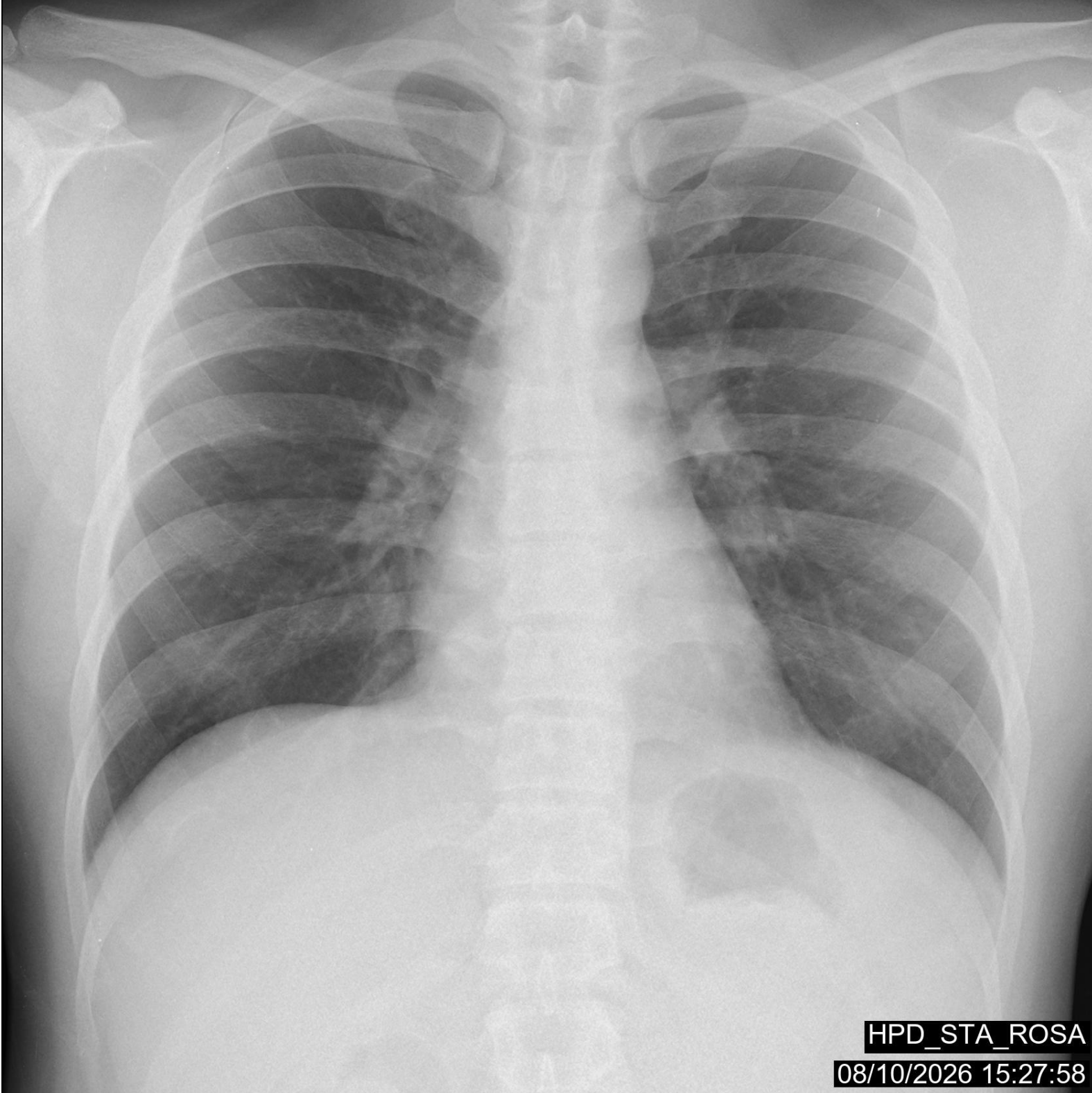

HPD_STA_ROSA

08/10/2026 15:27:58